

Biodentine TM XP

the Bio-Bulk Fill procedure 20



Pulp therapeutic

Restorative material

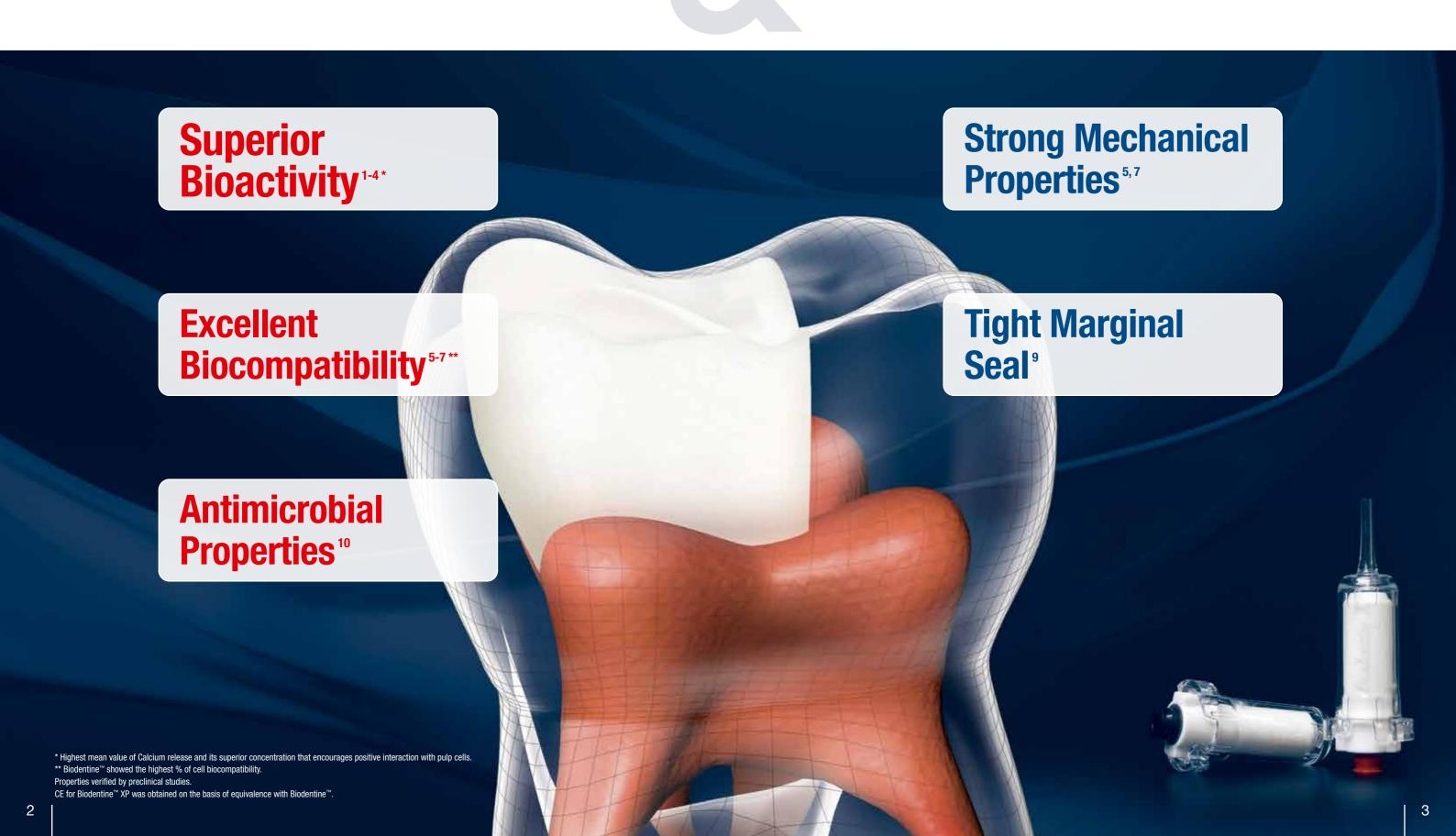

Pulp therapeutic

Restorative material

Superior Bioactivity 1-4

Favourable interaction with pulp cells

Dense dentinal bridge formation to protect pulp.

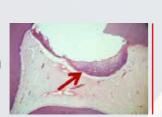

Remineralisation of damaged dentine.

Excellent Biocompatibility 5-7





cell death

Antimicrobial Properties 10,21

pH 10.99 at release and pH >11 maintained for 28 days.

Unfavourable environment for bacteria responsible for pain and secondary caries.

Strong Mechanical Properties^{7,8}

Similar to sound dentine

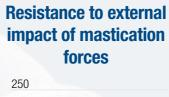

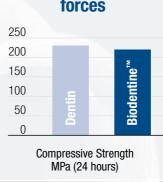

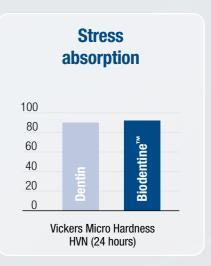

Tight Marginal Seal^{4,9,11}

shrinkage

Thanks to its resin-free formulation, long-lasting dimensional stability is ensured.

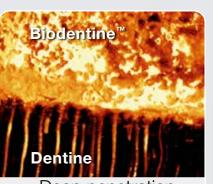

Deep penetration within dentine tubules.

Pulp therapeutic

Restorative material

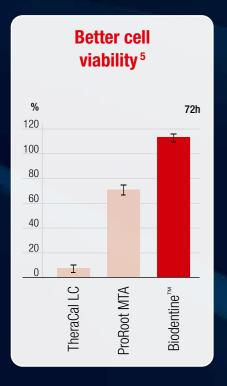

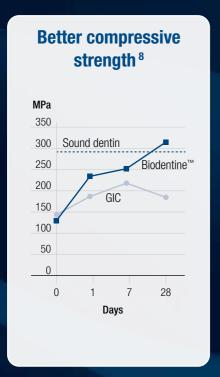

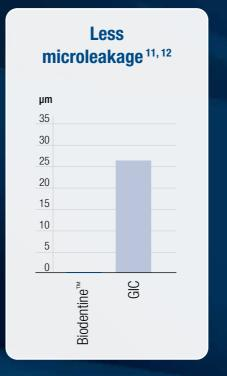

"Results reflect a percentage of cell viability compared to cells cultured without pulp capping materials, were considered 100%

Biodentine[™] exhibited > 100%, the highest percentage of cell biocompatibility among the tested pulp capping materials."

This value becomes quite

Internal data: Biodentine scientific file Poggio C et al. 2015

- specific feature of Biodentine[™] is its capacity to continue improving with time over several days until reaching 300 MPa after one month.
- stable and is in the range of the compressive strength of natural dentine (297 MPa)."
- Resistance to microleakage is important for preventing challenges such as the development of secondary aesthetic concerns, and

the potential for restoration

[™] Biodentine[™] exhibits superior

marginal sealing ability as

well as marginal adaptation

under composite resin as

compared to GIC."

Niranjan et al. 2016

failure."

Biodentine™ XP is THE unique material suited for

Bio-Bulk Fill procedure 17,20

Fill the entire cavity with only Biodentine™XP from the pulp to the DEJ.

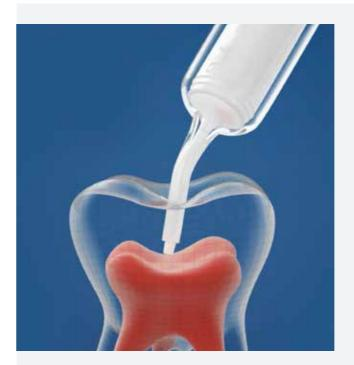

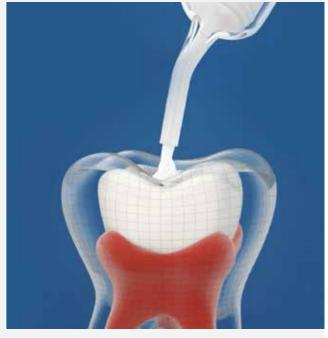

Final enamel restoration to be performed:

- → in the same session or
- in the second session, which can be performed between 2 weeks and 6 months later 18.

The full Bio-Bulk Fill procedure protocol²⁰



Pulp therapeutic



Restorative material

Success in you deep cavity restoration procedures

Success in your daily

Clinical success rate

Direct pulp capping

96.4%

Pulpotomy

93.9%

Indirect pulp capping

95.8%

When dentine thickness is:

- Less than 0.5 mm
- **Difficult to determine** in a clinical setting¹⁴

Using just one product, Biodentine™ XP lets you:

- Heal the pulp
- Preserve pulp vitality
- Save tooth structure²¹

12 of success of Biodentine[™] years | in the Bio-Bulk Fill procedure

Patient 1
1- and 12-year recall

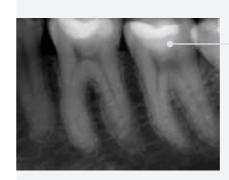

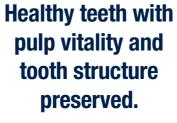

Patient 2 8-year recall

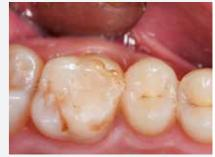

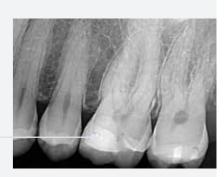

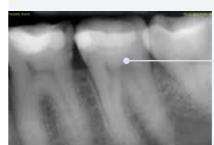

Cases by Prof. J. Sabbagh DDS, MSc, PhD, FICD, HDR

6.5 million teeth saved with Biodentine™®

Biodentine™XP in the Bio-Bulk Fill procedure



Time-saving

One-step cavity filling



Easy to use

Direct placement in the tooth



Daily convenience

Fewer steps in the procedure



Adapted to your practice

1- or 2-session procedure



Costeffective

1 product for dentine restoration*



Proven clinical success

multiple clinical trials



** Publications available at https://pubmed.ncbi.nlm.nih.gov/. CE for Biodentine™ XP was obtained on the basis of equivalence with Biodentine™.

Examples of Bio-Bulk Fill procedure in daily deep cavity restorations

Indirect pulp capping in one session

By Prof. J. Sabbagh

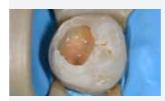

Cavity preparation.

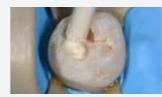

Biodentine[™] XP placemen Bio-Bulk Fill procedure.

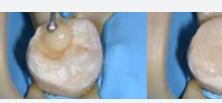

Final restoration using self-etch adhesive system and composite in the same session.

Indirect pulp capping in two sessions (final enamel restoration in two weeks)

By Dr. M. Ganowicz

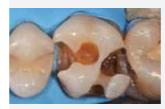

Tooth after preparation.

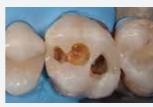

Restoration of the proximal walls with composite material.

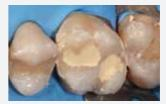

Filling of the rest of the cavity with $Biodentine^{TM}$.

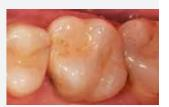

Final enamel restoration after two weeks.

Direct pulp capping in one session

By Dr. V. Tosco

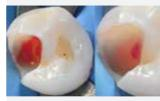

Clean cavity with pulp exposure.

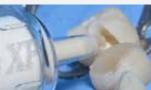

Injection of Biodentine™ XP.

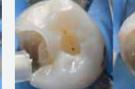

Hardering of bioceramic material before restoration.

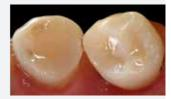

Final restoration using selective enamel etching and composite.

Pulpotomy in two sessions (final enamel restoration in two weeks)

By Dr. S. Herbst

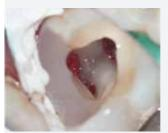

Complete pulpotomy with achieved hemostasis.

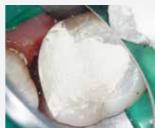

Bio-Bulk Fill procedure with Biodentine™.

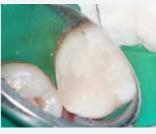

Final restoration using self-etch adhesive system and composite in a second session.

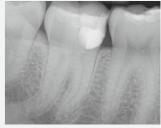

Radiology check.

* under final enamel restoration

Biodentine[™] XP will provide you with an optimal daily experience

Today, 1 out of 2⁽²²⁾ patients in your practice will come for:

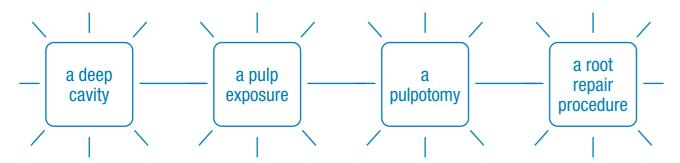

The ease of use and multiple indications of Biodentine[™] from the crown to the root will help you every day to treat your patients.

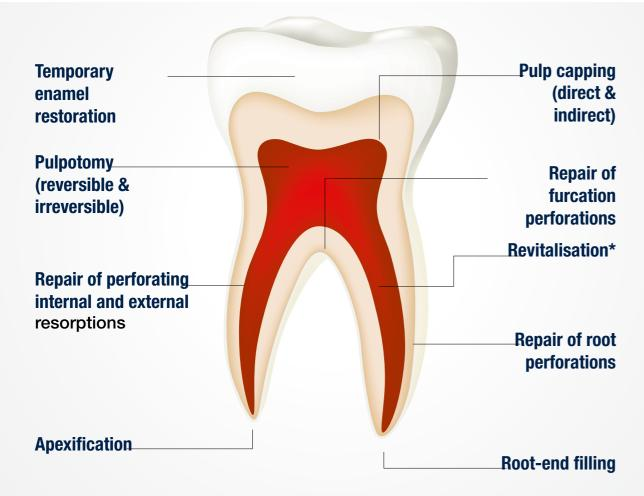

*Revitalisation procedure by means of revascularisation of permanent immature teeth with necrotic pulp

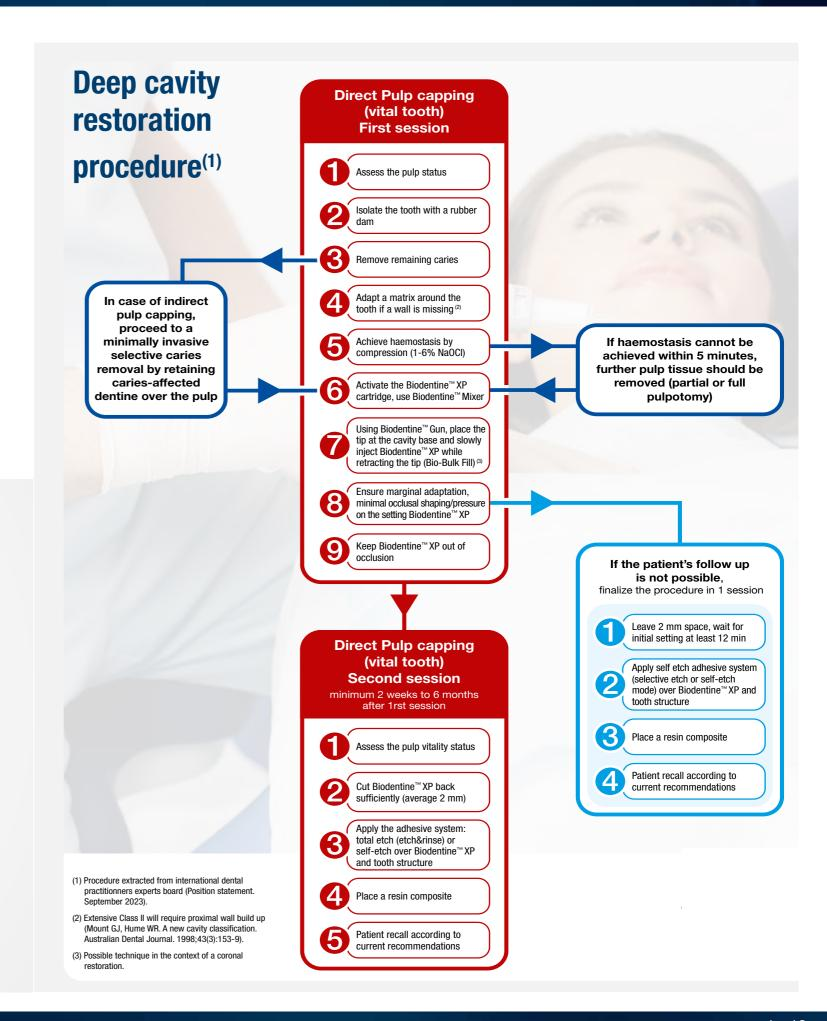

Biodentine[™] saves pulps EVEN with signs & symptoms of irreversible pulpitis

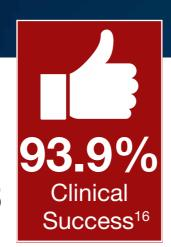

Vital Pulp Therapy

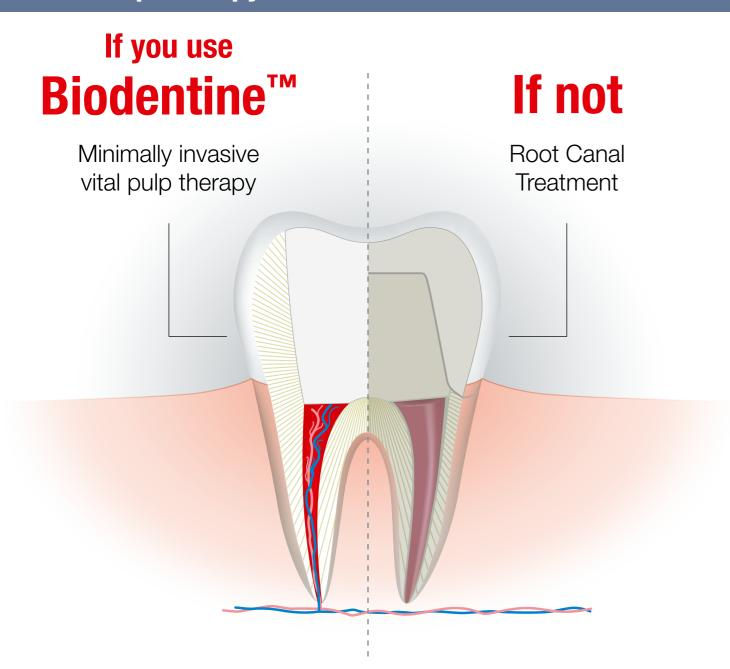

Managing carious pulp exposure



* European Society of Endodontology

- For class II capping of deep carious lesions an enhanced protocol should be used; including magnification, a disinfection irrigant and the application of a hydraulic calcium silicate cement.
- Carious exposure with symptoms indicative of irreversible pulpitis, when no rubber dam being used and instruments contaminated during caries removal, should be treated aseptically with pulpectomy.
- Alternatively full pulpotomy may be successful using an aseptic technique in cases where there is partial irreversible pulpitis in the coronal pulp.

Biodentine[™]: Step by step procedure

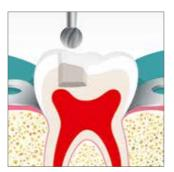

Proceed to caries excavation, first rinsing with 5% NaOCI, then using regular carbide/diamond burs.

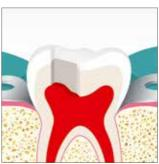

Let the pulp appear and allow bleeding.

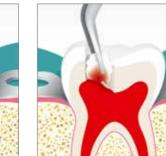

Control bleeding by applying a cotton pellet, moistened with 5% NaOCI.

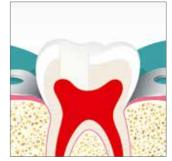

If bleeding control is achieved within 5 min, fill the cavity with Biodentine™ and proceed to final enamel restoration within 6 months.

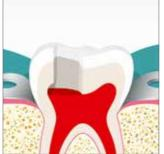

If not, remove a part of the pulp (partial pulpotomy) and resume attempt to control bleeding within 5 min

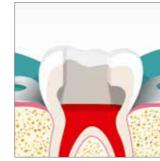

Perform progressive pulpotomy until bleeding control is achieved within 5 min.

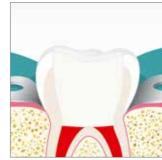

When the root canal entries are visible (full pulpotomy) and bleeding is controlled within 5 min, fill the cavity with Biodentine™ and proceed to final enamel restoration within 6 months.

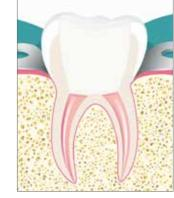

If bleeding control within 5 min is impossible to achieve, then do the root canal treatment of the tooth.

14 |

he unique herapeutic Restorative material

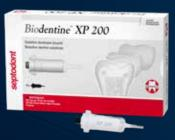

Biodentine XP 200 Box of 10 cartridges

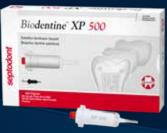

Biodentine XP 500 Box of 10 cartridges



Biodentine Mixer Box 1 mixer



Biodentine Gun Box 1 dispenser gun

References

- 1. Nowicka A et al. Tomographic Evaluation of Reparative Dentine Formation after Direct Pulp Capping with Ca(0H)2, MTA, Biodentine™, and Dentine Bonding System in Human Teeth. JOE. 2015.
- 2. Gong V et al. Nanoscale chemical surface characterization of four different types of dental pulp-capping materials. JOD. 2017.
- 3. Elbanna A et al. In vitro bioactivity of newly introduced dual-cured resin-modified calcium silicate cement. DRJ. 2022.
- 4. Bakhtiar H et al. Human Pulp Responses to Partial Pulpotomy Treatment with TheraCal as Compared with Biodentine™ and ProRoot MTA; A Clinical Trial. JOE. 2017.
- 5. Poggio C et al. In vitro cytotoxicity evaluation of different pulp capping materials: a comparative study. Archives of Industrial Hygiene and Toxicology. 2015.
- 6. Internal R&D data.
- 7. Internal data: Biodentine™ XP Scientific file. 2022 specific pages.
- 8. Internal data: Biodentine™ Scientific File, 2011 specific pages.
- 9. Atmeh et al. Dentine-cement interfacial interaction: calcium silicates and polyalkenoates. JOD. 2012.
- 10. Kaur M., Singh H., Dhillon J.S., Batra M., Saini M. MTA versus Biodentine™: Review of Literature with a Comparative Analysis. J. Clin. Diagn. Res. 2017.
- 11. Niranjan et al. A comparative microleakage evaluation of three different base materials in Class I cavity in deciduous molars in sandwich technique using dye penetration and dentine surface interface by scanning electron microscope Journal of Indian Society of Pedodontics and Preventive Dentistry. 2016.
- 12. Aljehani et al. Microleakage Among Different Dental Restorative Materials: Causes, Detection, and Impact on Marginal Integrity. JOHS. 2023.
- 13. Kaul S, Kumar A, Jasrotia A, et al. Comparative Analysis of Biodentine™, Calcium Hydroxide, and 2% Chlorhexidine with Resin-modified Glass Ionomer Cement as Indirect Pulp Capping Materials in Young Permanent Molars. J Contemp Dent Pract. 2021.
- 14. M. Al-Ali1,2 and J. Camilleri. The scientific management of deep carious lesions in vital teeth using contemporary materials A narrative review. Frontiers in Dental Medicine. 2022.
- 15. Parinyaprom, N. et al. Outcomes of Direct Pulp Capping by Using Either ProRoot Mineral Trioxide Aggregate or Biodentine™ in Permanent Teeth with Carious Pulp Exposure in 6- to 18-Year-Old Patients: A Randomized Controlled Trial. J. Endod. 44, 341-348. 2018.
- 16. Guang et al. Clinical observation and histopathological evaluation of pulp after pulpotomy of primary teeth with formocresol and Biodentine. Clinical observation and histopathological evaluation of pulp after pulpotomy of primary teeth with formocresol and Biodentine. CMB. 2022.
- 17. Internal R&D document RDRADEVPA00DM_283 Biodentine™ Bio-Bulk Fill statement. 2022.
- 18. Koubi et al. Clinical evaluation of the performance and safety of a new dentine substitute, Biodentine™, in the restoration of posterior teeth a prospective study. Clin Oral Investig. 2013.
- 19. Medical device vigilance data on 12th of March 2024 incl., 6 488 275 and 108 703 patients exposed to Biodentine™ and Biodentine™ XP.
- 20. Internal Septodont's document provided from Biodentine Expert Board 11th September 2023.
- 21. About I. Biodentine. Properties and Clinical Applications. Springer 2022.
- 22. AA+ Quanti Research 2019

Septodont Ltd

Units R & S - Orchard Business Centre - St Barnabas Close - Maidstone - Kent - ME16 0JZ

www.biodentinexp.co.uk









